MD RAMEEJA

07/12/2020 13:09:56

46 Years Female

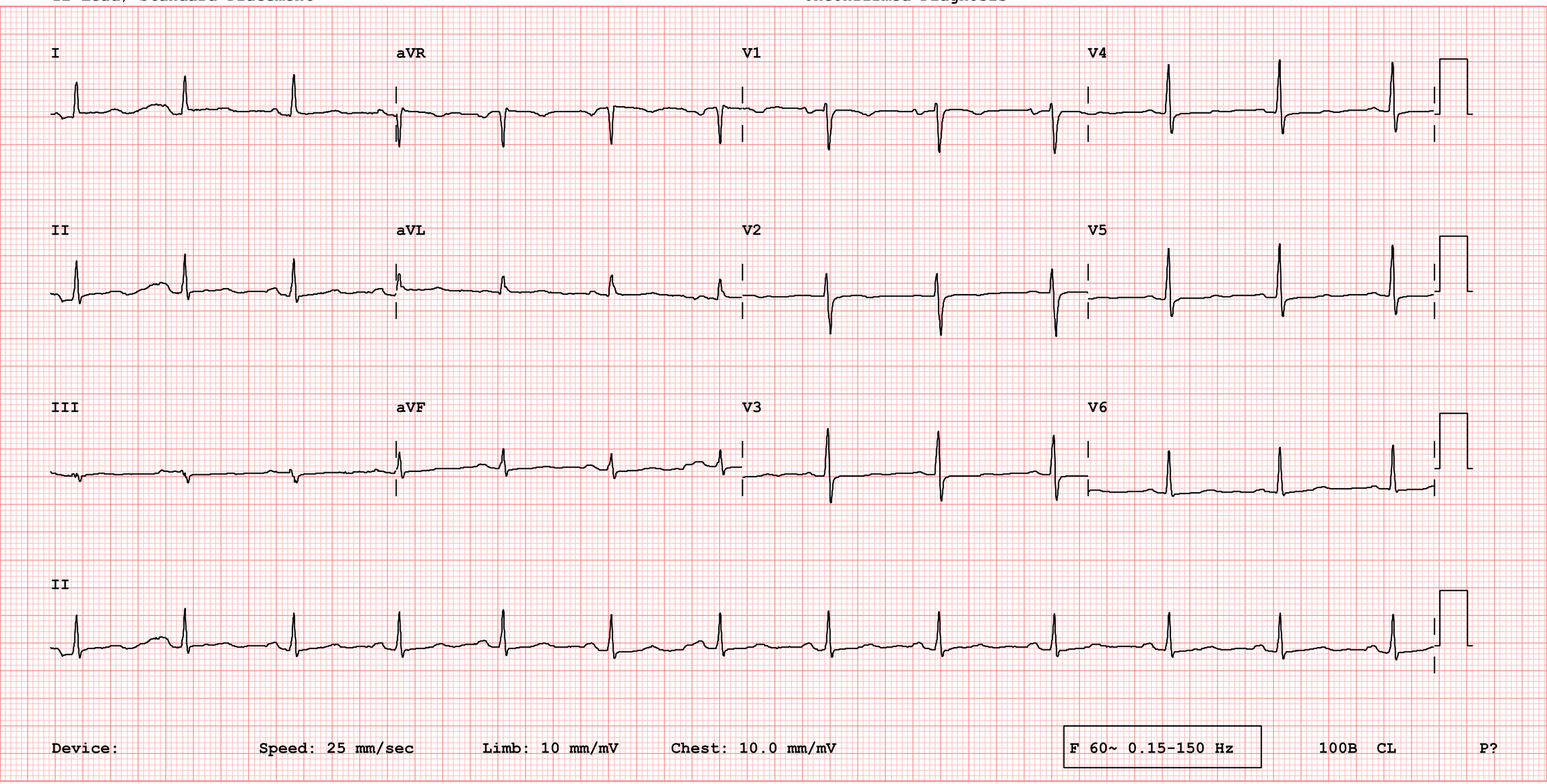
SRINIVASA HEART CENTRE,HNK,WGL.

Rate	76	. SINUS RHYTHM	normal P axis, V-rate 50- 99
RR	789	. BORDERLINE T ABNORMALITIES, ANTERIOR LEADS	T flat or neg, V2-V4
PR	160	. PROLONGED QT INTERVAL	QTc >510mS
QRSD	73	. BASELINE WANDER IN LEAD(S) V3,V6	
QT	552		
QTcB	621		
QTcF	597		
--AXIS--			
P	49		
QRS	21		
T	23		

- ABNORMAL ECG -

12 Lead; Standard Placement

Unconfirmed Diagnosis



Device: Speed: 25 mm/sec Limb: 10 mm/mV Chest: 10.0 mm/mV

F 60~ 0.15-150 Hz

100B CL P?